

Pt. Name:	امة اللطيف عبدالله محسن الحسني		Lab Number:	0250-2026	
Pt. Age:	32	Gender:	Female	Received date:	2026-01-13
Referred By:	د/ امة الكريم الحوري		Reported date:	2026-01-18	

## PATHOLOGY REPORT

Clinical Information.	Perineal mass.
Nature of specimen.	Excision.

### GROSS:

Fatty soft tissue measuring 10.5x5x2 cm.

### PHOTOGRAPH



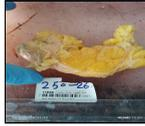

### MICROSCOPIC:

A benign, non-encapsulated soft tissue tumor formed of lobules of mature fat cells separated by delicate fibrovascular trabeculae. No evidence of malignancy.

### DIAGNOSIS:

#### Perineal mass, Excision:

- Lipoma.
- Negative for malignancy.

### Pathologist

Prof. Dr. Neveen Tahoun, MD, PhD  
18-01-2026

*Nerveen Tahoun*