

Pt. Name:	أروى أحمد شرف العززي		Lab Number:	0374-2026	
Pt. Age:	37 years.	Gender:	Female	Received date:	2026-01-19
Referred By:	د/ أروى الربيع		Reported date:	2026-01-24	

PATHOLOGY REPORT

Clinical Information.	Menorrhagia due to uterine fibroid.
Nature of specimen.	Myomectomy

GROSS:

One fibroid mass measured 6x4.5x4 cm, having a solid, firm, tan cut section.

PHOTOGRAPH



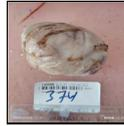

MICROSCOPIC:

Myometrial tumor is a benign leiomyoma formed of whorly bundles of mature smooth muscles separated by a fibrous stroma. No evidence of tumor necrosis. No evidence of atypia or malignancy.

DIAGNOSIS:

Myomectomy:

- Leiomyoma.
- Negative for malignancy.

Pathologist

Prof. Dr. Neveen Tahoun, MD, PhD
24-01-2026

Nerveen Tahoun