

<b>Pt. Name:</b>	بدرية يوسف عبده الحاج		<b>Lab Number:</b>	0417-2026	
<b>Pt. Age:</b>	6 years.	<b>Gender:</b>	Female	<b>Received date:</b>	2026-01-21
<b>Referred By:</b>	د/ نبيل عباد		<b>Reported date:</b>	2026-01-25	

## PATHOLOGY REPORT

<b>Clinical Information.</b>	Rt thoracotomy and decortication.
<b>Nature of specimen.</b>	Decortication

### GROSS:

Soft tissue fragments collectively measured 3.5x2.5x0.5 cm, totally embedded.

### PHOTOGRAPH



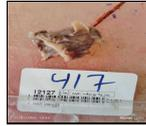

### MICROSCOPIC:

Fibrotic pleura with extensively ulcerated mesothelium and replacement by fibrinous deposits, capillary proliferation, interstitial hemorrhage and infiltration by neutrophils, lymphocytes and plasma cells with related dense fibrosis. No evidence of specific granulomas. No evidence of malignancy.

### DIAGNOSIS:

#### Rt . Pleural decortication:

- Chronic suppurative inflammation (encysted empyema) with fibrosis.
- Negative for specific granulomas.
- Negative for malignancy.

**Pathologist**

**Prof. Dr. Neveen Tahoun, MD, PhD**  
**25-01-2026**

*Nerveen Tahoun*