

Pt. Name:	ياسمين حميد محمد العيني		Lab Number:	0463-2026	
Pt. Age:	39 years.	Gender:	Female	Received date:	2026-01-23
Referred By:	د/ رباب المريش		Reported date:	2026-01-28	

PATHOLOGY REPORT

Clinical Information.	Right ovarian cyst.
Nature of specimen.	Ovarian cystectomy.

GROSS:

Intact ovarian cyst measured 7.5x7x6 cm, with smooth outer surface and attached fallopian tube 4 cm long. Opening revealed yellowish fluid.

PHOTOGRAPH



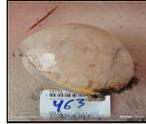

MICROSCOPIC:

A benign cystic ovarian tumor showing lining by a single layer of mucigenic columnar cells devoid of atypia. The lining assumes a focal papillary configuration. No evidence of stromal infiltration. No evidence of malignancy.

DIAGNOSIS:

Rt. Ovarian cystectomy:

- Benign mucinous cystadenoma.
- Negative for malignancy.

Pathologist

Prof. Dr. Neveen Tahoun, MD, PhD
28-01-2026

Nerveen Tahoun